RN ATI PEDIATRIC NURSING PROCTORED EXAM WITH NGN 2023

Question 1

| A nurse is providing teaching about home safety to the adult child of an older adult client who is postoperative following knee replacement surgery. Which of the following instructions should the nurse include? | |
|--|---|
| | • |
| Encourage the client to avoid wearing shoes at home. | |
| Place a throw rug over electrical cords. | |
| Mark the edges of the doorway to the house with tape. | |
| Ensure that area rugs have rubber backs. | |
| Question 2 | |

A nurse is planning care for a school-age child who is 4 hr postoperative following appendicitis. Which of the following actions should the nurse include in the plan of care?

Pause Remaining: 00:05:00

Apply a warm compress to the operative site once daily.
Administer analgesics on a scheduled basis for the first 24 hr.
Give cromolyn nebulized solution every 8 hr.
Offer small amounts of clear liquids 6 hr following surgery.

Question 3

A nurse in an emergency department is caring for a 3-year-old child who has suspected epiglottitis. Which of the following actions should the nurse take?

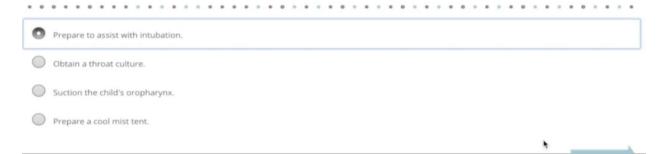

| Question 4 |
|---|
| Pause Remaining: 00:02:25 |
| A nurse is preparing to admit a 6-year-old with varicella to the pediatric unit. Which of the following actions should the nurse take? |
| Assign the child to a negative air pressure room. |
| Administer aspirin to the child for fever. |
| Use droplet precautions when caring for the child. |
| Assess the child for Koplik spots. |
| CONTINUE |
| Question 5 |
| |
| A nurse in a clinic is planning care for a child who has ADHD and is taking atomoxetine. Which of the following laboratory values should the nurse monitor? |
| |
| Liver function tests |
| Kidney function tests |
| Hemoglobin and hematocrit |
| Serum sodium and potassium |
| |

Question 6

·····

A nurse is caring for an adolescent client who has cystic fibrosis. Which of the following actions should the nurse instruct the client to take prior to initiating postural drainage?

Pause Remaining: 00:02:25

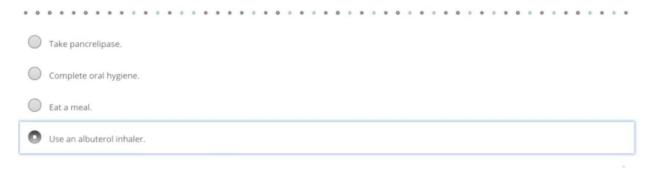

Question 7

| 6-year-old child Vomited 3 times in the past 24 hr Irritable behavior for the past 24 hr Respiratory infection started 3 days ago Brudzinski's and Kernig's signs positive | Obtain a prescription for pain medication. Collect blood cultures. Transport the child to obtain a CT scan. Initiate seizure precautions. |
|--|---|
| Irritable behavior for the past 24 hr Respiratory infection started 3 days ago Brudzinski's and Kernig's signs positive | Collect blood cultures. Transport the child to obtain a CT scan. |
| Brudzinski's and Kernig's signs positive | Collect blood cultures. Transport the child to obtain a CT scan. |
| • | Transport the child to obtain a CT scan. |
| uestion 8 | |
| uestion 8 | Initiate seizure precautions. |
| uestion 8 | |
| uestion 8 | |
| | rause kemanning, vo.vz.z.s |
| where is the children of each of any children observe hardshed and | |
| nurse is teaching a group of school-age children about healthy snack opti | ons. Which of the following shacks should the nurse include? |
| | |
| Cheesecake | |
| • • • • | |
| Air-popped popcorn | |
| Milkshake made with whole milk | |
| | |
| Baked potato chips | |
| uestion 9 | |
| | |
| | |
| A nurse is caring for a 9-year-old child at a clinic. The nur | se reviews the assessment findings. |
| | highlight the findings that require immediate follow-up. To t a finding, click on the finding again. |
| • • • • | |
| Assessn | |
| fingers a | ions easy and unlabored. Abdomen non-distended. Right forearm and re edematous. Ecchymotic area noted on outer aspect of the forearm. |
| reports a reports of sight arm pain. The parent states that several hours | Jise +2. Fingers slightly cool to touch. Child can move fingers and a mild "tingling" sensation. Child verbalizes a pain level of 4 on a scale A white the sensation is child verbalized as favored and the state of the senset |
| igo the child tripped and fell onto the sidewalk while playing stages o | Multiple areas of bruising are noted on lower extremities in various f healing, |
| outside. The child states, "I was running when we were playing, and I tripped over a curb." Child is supporting their arm across | ns |
| | iture 36.8° C (98.2° F) |
| Heart ra | te 102/min |
| | ory rate 22/min |
| Respirat | The second |
| Respirat BP 100/6 | o mm Hg saturation 98% on room air |

- ause remaining, 00.02.2.3

Question 10

| A nurse is caring for a 9-year-old child at a clinic. | The nurse should deter with which of the follow | | | sment finding | s are consistent |
|--|---|---------------------------------|--------------|------------------|------------------|
| Exhibit 1 Exhibit 2 Exhibit 3 | For each potential condition, click to specify if the assessment findings are consistent with a sprain, a fracture, or a dislocation. Each finding may support more than 1 condition. | | | | |
| Vital Signs | | | | | |
| 1000: | | • • • | • • • • | • • • • • | |
| | Assessment Findings | Sprain | Fracture | Dislocation | |
| Femperature 36.8° C (98.2° F) Heart rate 102/min | Edema | \checkmark | \checkmark | \checkmark | |
| Respiratory rate 22/min | Ecchymosis | | ~ | | |
| 3P 100/60 mm Hg Dxygen saturation 98% on room air | Pain level | \checkmark | ~ | ~ | |
| | Sensation | | | | |
| The nurse is continuing to care for the child. Exhibit 1 Exhibit 2 Exhibit 3 Exhibit 4 Exhibit 5 | Complete the following | | nce by usin | | options. |
| | - | risk for de | veloping Se | g the lists of o | as |
| Exhibit 1 Exhibit 2 Exhibit 3 Exhibit 4 Exhibit 5 Provider Prescriptions 1030: | The child is at highest r | risk for de | veloping Se | g the lists of o | options. |
| Exhibit 1 Exhibit 2 Exhibit 3 Exhibit 4 Exhibit 5 Provider Prescriptions 030: Dbtain x-rays of right arm, wrist, and elbow. uestion 12 | The child is at highest r evidenced by the child | is Select | entence by | g the lists of d | as of options. |
| Exhibit 1 Exhibit 2 Exhibit 3 Exhibit 4 Exhibit 5 Provider Prescriptions 030: Dotain x-rays of right arm, wrist, and elbow. uestion 12 | Complete the fol | risk for de 's <u>Select</u> | entence by | g the lists of d | as of options. |
| Exhibit 1 Exhibit 2 Exhibit 3 Exhibit 4 Exhibit 5 Provider Prescriptions 030: 030: 030: 030: Obtain x-rays of right arm, wrist, and elbow. 040: 050: 050: Uestion 12 Exhibit 3 Exhibit 4 Exhibit 5 Exhibit 1 Exhibit 2 Exhibit 3 Exhibit 4 | Complete the fol | lowing s | entence by | g the lists of d | as |
| Exhibit 1 Exhibit 2 Exhibit 3 Exhibit 4 Exhibit 5 Provider Prescriptions 030: 030: Obtain x-rays of right arm, wrist, and elbow. uestion 12 he nurse is continuing to care for the child. Exhibit 1 Exhibit 2 Exhibit 3 Exhibit 4 Exhibit 5 | The child is at highest r evidenced by the child Complete the fol The child is at high | lowing s | entence by | g the lists of d | as |
| Exhibit 1 Exhibit 2 Exhibit 3 Exhibit 4 Exhibit 5 Provider Prescriptions 030: Obtain x-rays of right arm, wrist, and elbow. uestion 12 The nurse is continuing to care for the child. | Complete the fol The child is at highest revidenced by the child | lowing s | entence by | g the lists of d | as |

Respirations easy and unlabored. Abdomen nondistended. Right forearm and fingers are edematous. Ecchymotic area noted on outer aspect of the forearm. Radial pulse +2. Fingers slightly cool to touch. Child can move fingers and reports a mild "tingling" sensation. Child verbalizes a pain level of 4 on a scale of 0 to 10. Abrasion noted on right knee. No active bleeding. Multiple areas of bruising noted on lower extremities in various stages of healing.

Question 13